CASE REPORT

Open Access

CrossMark

Mammary gland tumors in a male Cocker Spaniel

Soon-Chan Kwon^{1†}, Dae-Young Yoo^{2†}, Minho Ko¹, Kwon-Young Lee³, Ho-Hyun Kwak⁴, In-Chul Park⁵, In-Koo Hwang², Jung-Hoon Choi³ and Jin-Young Chung^{1*}

Abstract

Background: Mammary gland tumors are the most common tumors in sexually intact female dogs; however, they are rare in male dogs. This study was conducted to investigate the relationship between sexual hormones and mammary gland tumors in a male dog.

Case presentation: A 13-year-old, intact male Cocker Spaniel presented to the Veterinary Teaching Hospital of Kangwon National University, Republic of Korea, with an acute right ruptured caudal abdominal mass. Physical examination revealed a 14 \times 14 cm ruptured mass in the right caudal abdomen, as well as a 1.5 \times 1.5 cm mass in the first right mammary gland. The estrogen and progesterone concentrations in serum were within normal levels. Total mastectomy was done on the right side mammary glands. Following surgery, the site was fully recovered; however, a mass that had grown to 2 \times 2 cm was found in the left fifth mammary gland and a testis tumor was also found over the period of 4 months. Mastectomy was performed on the left caudal mammary gland and castration was also performed. After the final surgery, the dog fully recovered. Histopathological examination of all three masses revealed high grade mammary adenocarcinoma in the mammary gland and the testis was diagnosed as Leydig cell adenoma. Immunohistochemical analysis revealed that the estrogen and progesterone receptors were expressed on limited cells in mammary and testis tumors.

Conclusion: The results of this study suggest that mammary tumors and testes tumors can occur in male dogs without relationship to female sexual hormone.

Keywords: Adenocarcinoma, Dog, Estrogen receptor, Male, Mammary gland tumor, Progesterone receptor

Background

Mammary gland tumors are the most common tumors in sexually intact female dogs [1]. Most mammary gland tumors in female dogs are of epithelial origin, and approximately 50% are malignant [2, 3]. The main suspected risk factors for mammary tumors are age, hormone exposure, and breed. Mammary tumors affect middle-age and older dogs, and tend to be more common in smaller breeds [1]. Previous studies suggested that early spayed female dogs have reduced risk of mammary





© The Author(s) 2017. This article is distributed under the terms of the Creative Commons Attribution 4.0 International License (http://creativecommons.org/licenses/by/4.0/), which permits unrestricted use, distribution, and reproduction in any medium, provided you give appropriate credit to the original author(s) and the source, provide a link to the Creative Commons license, and indicate if changes were made. The Creative Commons Public Domain Dedication waiver (http://creativecommons.org/ publicdomain/zero/1.0/) applies to the data made available in this article, unless otherwise stated.

^{*}Correspondence: jychung77@gmail.com

[†]Soon-Chan Kwon and Dae-Young Yoo contributed equally to this work ¹ Department of Veterinary Internal Medicine and Institute of Veterinary Science, College of Veterinary Medicine, Kangwon National University, Chuncheon 200-701, Republic of Korea

Full list of author information is available at the end of the article

hormones can involve mammary gland tumors in some cases.

Mammary gland tumors are rare in male dogs, as indicated by their being 62 times less likely to develop mammary gland tumors than female dogs [7]. Breast cancer in men is also uncommon in humans, accounting for only 1% of all diagnosed breast cancers [8]. The possible risk factors of breast cancers in men include increasing age, testicular injury, obesity, gynecomastia, Klinefelter's syndrome and a family history of breast cancer [9, 10]. Accordingly, sexual hormones are a suspected factor of breast cancer in men, and various studies of the relationship between breast cancer in men and sexual hormones have been conducted [11, 12].

The present study was conducted to investigate the relationship between sexual hormone and mammary gland tumors in a male dog, which is especially rare in veterinary medicine.

Case presentation

A 13-year-old, intact male Cocker Spaniel presented to the Veterinary Teaching Hospital of Kangwon National University, Republic of Korea with an acute right ruptured caudal abdominal mass. Three months before coming to Kangwon National University, a mass was found and developed for three months. Physical examination revealed a 14×14 cm ruptured mass in the right caudal abdomen found, as well as a 1.5×1.5 cm mass in the first right mammary gland. Hematological analysis revealed moderate neutrophilia. Abnormality in the serum biochemistry included elevated gamma-glutamyl transferase and alkaline phosphatase. The estrogen (42.5 pg/ ml: reference range is 31.5-65.4 pg/ml) and progesterone (<0.2 ng/ml: <1.0 ng/ml in the anestrus phase) levels in the serum were within the normal ranges. Assessment of estrogen was performed by chemiluminescent immunoassay in IDEXX Estradiol by RIA, while progesterone was assessed using an IMMULITE kit (IDEXX Reference Laboratories, Westbrook, ME, USA). Nothing remarkable were observed upon thoracic radiography; however, two superficial masses were identified during abdominal radiography. Abdominal ultrasonography demonstrated that there were no abnormal changes in the regional lymph nodes. Total mastectomy of the right side mammary glands was conducted. After surgery, the surgery site was fully recovered; however, a mass was found in the left fifth mammary gland that had grown to 2×2 cm over 119 days, as well as a testis tumor. The mass was removed and castration was performed. The dog fully recovered and there was no recurrence on the resident left mammary region as of 750 days after the last surgery.

Microscopic examination of these three mammary gland masses revealed a moderate to high grade invasive

mammary carcinoma in a benign mixed tumor [3, 13, 14]. The masses were uncapsulated and exhibited stromal invasion in some locations (Fig. 1a–c). Tumor cells were pleomorphic, ranging from columnar to cuboidal to more polygonal, forming cords, variably-sized nests or glands (Fig. 1e). These cells had scant to moderate cytoplasm with moderate anisokaryosis and coarse to hyperchromatic nuclei. Variable amounts of chondroid and osseous matrices and diffused mast cells were observed within the supporting stromal connective tissue of the mass (Fig. 1d–f).

The microscopic features of the masses in the testis were revealed as Leydig cells adenoma and showed characteristic trabecular structures separated by thin fibrovascular structures. These neoplastic cells had an epithelial or columnar amphophilic cytoplasm with monomorphic round nuclei. Degenerating seminiferous tubules were also observed in the tumor region. However, mitotic features were not seen in tumor regions (Fig. 2a, b). No significant morphological changes in seminiferous tubules or interstitial tissues were observed in non-tumor regions (Fig. 2c).

For immunohistochemical analysis, estrogen receptor alpha (ER α , 1:200, anti-estrogen receptor alpha antibody [E115], Abcam, Korea) and progesterone receptor (PR, 1:200, anti-progesterone receptor antibody [PR-AT 4.14], Abcam, Korea) were used in three mammary tumors and testis.

In the mammary tumor, ER α -immunoreactivity was detected in the tumor tissues; however, only a few epithelial cells adjacent to the duct and invasive region were immunopositive for ER α (Fig. 1g–i). In the stromal tissue of the mass, some darkly stained large ER α -immunoreactive cells were observed (Fig. 1g–i). These cells were identified as mast cells based on their morphology and the results of toluidine blue staining (Fig. 1m–o). PR- immunoreactivity was also observed in mammary tumor tissues with similar patterns as for ER α (Fig. 1j–l).

ERα-immunoreactivity was detected in the spermatogonia, spermatocytes, spermatids and Sertoli cells of the seminiferous tubule in both tumor and non-tumor regions. Some ERa-immunoreactive-Leydig cells were also observed in the non-tumor regions. However, ERαimmunoreactive Leydig cells were not observed in the tumor region (Fig. 2d, e). PR-immunoreactivity was also observed in the seminiferous tubules of tumor and non-tumor regions (Fig. 2g-i). Spermatocytes and some Leydig cells were darkly stained with PR, and round spermatids were weakly stained with PR in the non-tumor region (Fig. 2h, i). Scant PR-immunoreactive spermatogonia were also observed (Fig. 2i). Most Leydig cells in the tumor region were not positive for PR antibody, except for a few PR-immunoreactive Leydig cells in the boundary of tumor and non-tumor regions (Fig. 2h).

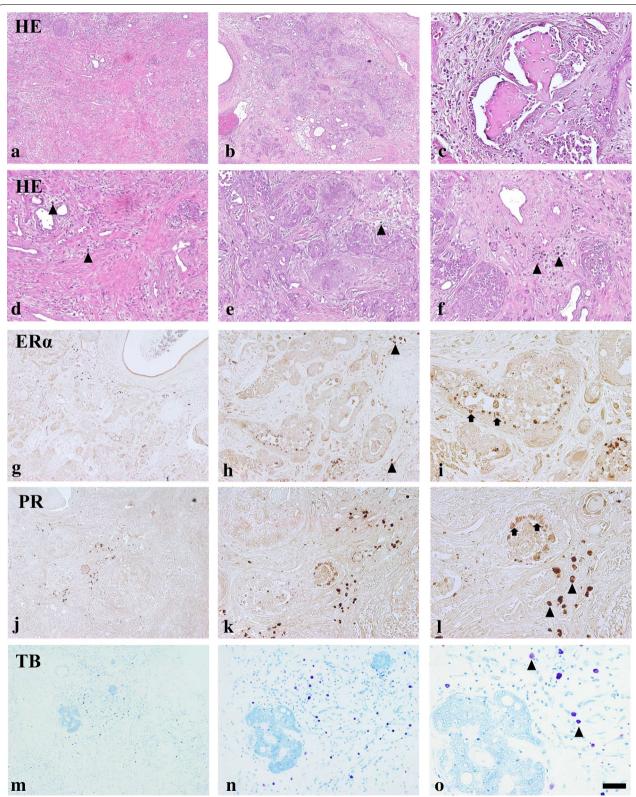

Fig. 1 Low and high magnification photos of various regions of the mammary tumor, HE. Desmoplasia (**a**, **d**), chondroid components (**b**, **e**), osseous tissues adjacent duts (**c**) and diffused mast cells (*arrowheads*) in stroma (**f**). Immunohistochemistry of ERα (**g**–**i**) and PR (**j**–**I**) in the tumor. *Toluidine blue* (TB) staining for mast cells (**n**–**0**). *Arrows* indicate epithelial cells. *Scale bars* 250 µm (**a**, **b**, **g**, **j**, **m**), 100 µm (**c**–**f**, **h**, **k**, **n**) and 50 µm (**i**, **I**, **p**)

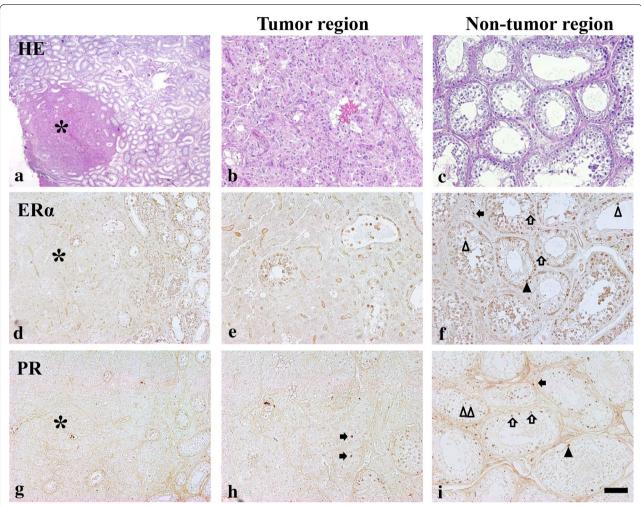

Fig. 2 Leydig cells adenoma in the testis (**a**), HE. High magnification photos of tumor region (*asterisk*, **b**) and non-tumor region (**c**). Immunohistochemistry of ERα (**d**, **e**) and PR (**g**–**i**) in the tumor and non-tumor regions of the testis. *Arrowheads* (spermatogonium), *arrows* (Leydig cells), *open arrowheads* (spermatocytes), *open arrows* (spermatids). *Scale bars* 400 μm (**a**), 200 μm (**d**, **g**), 100 μm (**b**, **c**, **e**, **f**, **h**, **i**)

Conclusions

The influence of sexual hormones in tumorigenesis has been investigated in various species, including dogs [1]. Sexual hormones, including estrogen and progesterone, are essential for physiological mammary growth and development, not only during pregnancy, but throughout the reproductive cycle [15]. The effects of these hormones are mediated via binding to their own receptors [16]. It can be assumed that changes in both ER and PR in any tissue indicate that there are estrogen and progesterone hormonal effects on related tissues [17]. Accordingly, many studies have investigated the expression of ER and PR in mammary gland tumors [16, 17], and hormonal therapies using hormone receptor antagonists have been attempted in mammary gland tumors based on these studies. Surgical excision is the first line treatment of veterinary mammary tumors. However approximately one-third of these tumors will recur and metastasize [18]. Therefore to prevent recurrence and metastasis, other trials, including chemotherapy, should be considered. One study showed that PR antagonist had PR expression related inhibiting effects on proliferation of canine mammary carcinoma cells [19].

Contrary to these findings, some studies have also shown that estrogen levels in inflammatory mammary carcinoma in female dogs were lower than when compared to animals with other carcinoma subtypes [20]. These results conflict with the opinion that sexual hormones influence tumorigenesis in mammary gland tumors. Therefore it is doubtful that early spaying in dogs can decrease the risk of mammary tumors. Actually, the strength in evidence for a preventive effect of neutering has been questioned [21]. Some groups have shown that ER α is down-regulated in high grade breast cancer. The expression of ER α and PR is related to the clinical and biological specificity of the breast cancer [22, 23]. Based on these results, we can assume that the grade of the mammary gland tumors is an important factor in expression of ER α and PR in mammary gland tumors.

Breast cancer in men is rare, and most instances have been diagnosed as malignancies [9]. Breast cancer in men has also been considered to be related to estrogen and progesterone, with approximately 65–80 and 90% of breast cancer cases in men being ER and PR positive, respectively [24, 25]. However, under similar conditions, we can assume that 20–35% of breast cancer in men is not associated with ER and that 10% of breast cancer in men is not associated with PR.

Few studies have investigated mammary gland tumors in male dogs, and only one has reported their diagnosis in male dogs with a subsequent assessment of these dogs [7]. In this study, seven of eight dogs had benign tumors, while only one dog suffered from malignant tumor. There were also no recurrences in the seven dogs with benign tumors, but one dog with malignant tumor developed local recurrence. Identification of the new tumor was noted approximately 115 days after the original diagnosis in this dog. ER expression was intense and occurred in neoplastic cells, while PR expression was less intense in neoplastic cells in most dogs. Unfortunately in this study, they could not confirm the relationship between castration and mammary tumors in male dogs [7].

In the present study, a male dog presented with mammary tumors. Following the first mastectomy, high grade mammary adenocarcinoma was diagnosed. However, a new mammary gland tumor occurred after 119 days as well as a testis tumor. Upon histopathological examination, the testicular tumor was diagnosed as Leydig cell adenoma. There had been no recurrence as of 750 days after surgical removal. However, these findings are not sufficient to explain the relationship between castration and mammary tumors in this case or in male dogs. In this study, there was no clear expression of ER and PR in neoplastic cells of mammary tumors and testis tumors. These results conflict with previous reports that estrogen is highly produced in the Leydig cell adenoma in some cases [26]. We can only assume that the high grade adenocarcinoma in mammary glands affected the expression of ER and PR in neoplastic cells.

This study confirmed the presence of malignant mammary tumors and Leydig cell adenoma of the testis in one male dog. The results suggests that mammary tumors and testes tumors in male dogs can occur without relationship to female sexual hormones.

Abbreviations

ER: estrogen receptor; ERa: estrogen receptor alpha; PR: progesterone receptor.

Authors' contributions

SK and DY wrote the manuscript. MK, HK, and IP were involved in the clinical handling of this case. KL, IH and JC were involved in discussion regarding the immunohistochemistry. JC was involved organizing and drafting the manuscript. All authors contributed to critical revision of the manuscript. All authors read and approved the final manuscript.

Author details

¹ Department of Veterinary Internal Medicine and Institute of Veterinary Science, College of Veterinary Medicine, Kangwon National University, Chuncheon 200-701, Republic of Korea. ² Department of Anatomy and Cell Biology, College of Veterinary Medicine, and Research Institute for Veterinary Science, Seoul National University, Seoul 151-742, Republic of Korea. ³ Department of Anatomy, College of Veterinary Medicine, Kangwon National University, Chuncheon 200-701, Republic of Korea. ⁴ Department of Veterinary Surgery, College of Veterinary Medicine, Kangwon National University, Chuncheon 200-701, Republic of Korea. ⁵ Department of Veterinary Radiology, College of Veterinary Medicine, Kangwon National University, Chuncheon 200-701, Republic of Korea. ⁵ Department of Veterinary Radiology, College of Veterinary Medicine, Kangwon National University, Chuncheon 200-701, Republic of Korea.

Competing interests

The authors declare that they have no competing interests.

Availability of data and materials

The authors confirm that materials described in the manuscript will be freely available to any scientist wishing to use them for non-commercial purposes.

Consent for publication

The animal owner gave informed consent for publications.

Ethics approval and consent to participate

Ethics approval was not needed because all the information was obtained from clinical diagnosis. The animal owner gave informed consent to participation.

Funding

This work was supported by Basic Science Research Program through the National Research Foundation of Korea (NRF) funded by the Ministry of Science, ICT & Future Planning (NRF-2014R1A1A1004339).

Publisher's Note

Springer Nature remains neutral with regard to jurisdictional claims in published maps and institutional affiliations.

Received: 8 December 2016 Accepted: 7 April 2017 Published online: 11 April 2017

References

- Moe L. Population-based incidence of mammary tumours in some dog breeds. J Reprod Fertil Suppl. 2001;57:439–43.
- 2. Gilbertson SR, Kurzman ID, Zachrau RE, Hurvitz AI, Black MM. Canine mammary epithelial neoplasms: biologic implications of morphologic characteristics assessed in 232 dogs. Vet Pathol. 1983;20:127–42.
- Goldschmidt M, Pena L, Rasotto R, Zappulli V. Classification and grading of canine mammary tumors. Vet Pathol. 2011;48:117–31.
- Schneider R, Dorn CR, Taylor DO. Factors influencing canine mammary cancer development and postsurgical survival. J Natl Cancer Inst. 1969;43:1249–61.
- Stovring M, Moe L, Glattre E. A population-based case-control study of canine mammary tumours and clinical use of medroxyprogesterone acetate. APMIS. 1997;105:590–6.
- 6. Nieto A, Pena L, Perez-Alenza MD, Sanchez MA, Flores JM, Castano M. Immunohistologic detection of estrogen receptor alpha in canine

mammary tumors: clinical and pathologic associations and prognostic significance. Vet Pathol. 2000;37:239–47.

- Saba CF, Rogers KS, Newman SJ, Mauldin GE, Vail DM. Mammary gland tumors in male dogs. J Vet Intern Med. 2007;21:1056–9.
- Jemal A, Siegel R, Ward E, Hao Y, Xu J, Murray T, Thun MJ. Cancer statistics, 2008. CA Cancer J Clin. 2008;58:71–96.
- Crichlow RW, Galt SW. Male breast cancer. Surg Clin North Am. 1990;70:1165–77.
- Demeter JG, Waterman NG, Verdi GD. Familial male breast carcinoma. Cancer. 1990;65:2342–3.
- Hong JH, Ha KS, Jung YH, Won HS, An HJ, Lee GJ, Kang D, Park JC, Park S, Byun JH, et al. Clinical features of male breast cancer: experiences from seven institutions over 20 years. Cancer Res Treat. 2016;48:1389.
- Zografos E, Gazouli M, Tsangaris G, Marinos E. The significance of proteomic biomarkers in male breast cancer. Cancer Genom Proteom. 2016;13:183–90.
- 13. Hampe JF, Misdorp W. Tumours and dysplasias of the mammary gland. Bull World Health Organ. 1974;50:111–33.
- Dantas Cassali G, Cavalheiro Bertagnolli A, Ferreira E, Araujo Damasceno K, de Oliveira Gamba C, Bonolo de Campos C. Canine mammary mixed tumours: a review. Vet Med Int. 2012;2012:274608.
- Sorenmo KU, Rasotto R, Zappulli V, Goldschmidt MH. Development, anatomy, histology, lymphatic drainage, clinical features, and cell differentiation markers of canine mammary gland neoplasms. Vet Pathol. 2011;48:85–97.
- 16. Rehm S, Stanislaus DJ, Williams AM. Estrous cycle-dependent histology and review of sex steroid receptor expression in dog reproductive tissues and mammary gland and associated hormone levels. Birth Defects Res B Dev Reprod Toxicol. 2007;80:233–45.
- 17. Donnay I, Rauis J, Devleeschouwer N, Wouters-Ballman P, Leclercq G, Verstegen J. Comparison of estrogen and progesterone receptor

expression in normal and tumor mammary tissues from dogs. Am J Vet Res. 1995;56:1188–94.

- Withrow SJ, Vail DM, Page RL. Withrow & MacEwen's small animal clinical oncology. 5th ed. St. Louis: Elsevier; 2013.
- Guil-Luna S, Sanchez-Cespedes R, Millan Y, De Andres FJ, Rollon E, Domingo V, Guscetti F, de Las Martin, Mulas J. Aglepristone decreases proliferation in progesterone receptor-positive canine mammary carcinomas. J Vet Intern Med. 2011;25:518–23.
- Illera JC, Perez-Alenza MD, Nieto A, Jimenez MA, Silvan G, Dunner S, Pena L. Steroids and receptors in canine mammary cancer. Steroids. 2006;71:541–8.
- 21. Beauvais W, Cardwell JM, Brodbelt DC. The effect of neutering on the risk of mammary tumours in dogs–a systematic review. J Small Anim Pract. 2012;53:314–22.
- Bernoux A, de Cremoux P, Laine-Bidron C, Martin EC, Asselain B, Magdelenat H. Estrogen receptor negative and progesterone receptor positive primary breast cancer: pathological characteristics and clinical outcome. Institut Curie Breast Cancer Study Group. Breast Cancer Res Treat. 1998:49:219–25.
- Pan X, Zhou T, Tai YH, Wang C, Zhao J, Cao Y, Chen Y, Zhang PJ, Yu M, Zhen C, et al. Elevated expression of CUEDC2 protein confers endocrine resistance in breast cancer. Nat Med. 2011;17:708–14.
- Friedman MA, Hoffman PG Jr, Dandolos EM, Lagios MD, Johnston WH, Siiteri PK. Estrogen receptors in male breast cancer: clinical and pathologic correlations. Cancer. 1981;47:134–7.
- Serdy KM, Leone JP, Dabbs DJ, Bhargava R. Male breast cancer: a singleinstitution clinicopathologic and immunohistochemical study. Am J Clin Pathol. 2017.
- Dreimanis U, Vargmar K, Falk T, Cigut M, Toresson L. Evaluation of preputial cytology in diagnosing oestrogen producing testicular tumours in dogs. J Small Anim Pract. 2012;53:536–41.

Submit your next manuscript to BioMed Central and we will help you at every step:

- We accept pre-submission inquiries
- Our selector tool helps you to find the most relevant journal
- We provide round the clock customer support
- Convenient online submission
- Thorough peer review
- Inclusion in PubMed and all major indexing services
- Maximum visibility for your research
 Submit your manuscript at

www.biomedcentral.com/submit

