Open Access



Bowel incarceration within the vaginal tunic in a three-and-half-year-old bilaterally cryptorchid Lhasa Apso

Dorcas Oyueley Kodie[®], Noah Segun Oyetayo[®], Oladotun Solomon Awoyemi[®], Cecelia Omowunmi Oguntoye[®] and Oghenemega David Eyarefe^{*}[®]

Abstract

Background: Cryptorchidism in dogs is of clinical concern due to its association with development of Sertoli cell tumours, seminomas and spermatic cord torsion. A patent inguinal ring has been found as a risk factor for peritoneal content migration and inguinal hernias. This study reports a case of bowel migration through a patent inguinal ring in a bilaterally cryptorchid dog and incarceration within the vaginal tunic of the left testicle.

Case presentation: A three-and-a-half-year-old bilaterally cryptorchid Lhasa Apso with a history of anorexia, vomiting, stranguria and inability to defecate was diagnosed with bowel incarceration in the vaginal tunic of a retained left testicle. Surgery performed under epidural anaesthesia with acepromazine/butorphanol premedication revealed a loop of the colon entrapped in the vaginal tunic of the retained left testicle. The incarcerated bowel was thoroughly examined for viability and repositioned into the abdominal cavity. The inguinal ring was repaired and bilateral cryptorchidectomy performed.

Conclusion: Cryptorchidectomy in dogs is often considered when there is concern for neoplasm or torsion of retained testes. However, this report suggests that cryptorchidectomy should be considered also to preclude the possibility of bowel obstructive emergencies.

Keywords: Bowel obstructive emergency, Cryptorchidectomy, Tunica vaginalis

Background

Cryptorchidism in dogs, a congenital failure of one or both testes to descend into the scrotum within 6 months after birth [1-3], is associated with a potential non-closure of the inguinal ring [2, 4]. The condition is of clinical concern as such dogs have an increased risk of developing Sertoli cell tumours, seminomas, and spermatic cord torsion [5, 6]. In male dogs' normal reproductive organ development, the testes migrate from the abdominal cavity through the inguinal ring and descend into the scrotum following contraction of the gubernaculum under

*Correspondence: odeyarefe@gmail.com

the influence of androgens secreted by Leydig cells [5, 7]. The tunica vaginalis is a pouch of serous membrane derived from the vaginal process of the peritoneum. It envelops the testis, its ducts and spermatic cord and continues through the inguinal canal, lining the interior of the scrotum [8]. When the testicles fail to descend, they may be located either in the abdominal cavity or inguinal canal [3, 4]. Following descent of the testes, the inguinal ring contracts (seals up). However, in cryptorchid dogs, the inguinal ring subsists as a potential opening, which has been viewed as a risk factor for inguinal hernias [9]. This may be further exacerbated by the low testosterone levels causing muscle weakness in bilaterally cryptorchid dogs [10, 11].



© The Author(s) 2021. This article is licensed under a Creative Commons Attribution 4.0 International License, which permits use, sharing, adaptation, distribution and reproduction in any medium or format, as long as you give appropriate credit to the original author(s) and the source, provide a link to the Creative Commons licence, and indicate if changes were made. The images or other third party material in this article are included in the article's Creative Commons licence, unless indicated otherwise in a credit line to the material. If material is not included in the article's Creative Commons licence and your intended use is not permitted by statutory regulation or exceeds the permitted use, you will need to obtain permission directly from the copyright holder. To view a copy of this licence, visit http://creativecommons.org/licenses/by/4.0/. The Creative Commons Public Domain Dedication waiver (http://creativecommons.org/publicdomain/

Department of Veterinary Surgery and Radiology, Faculty of Veterinary Medicine, University of Ibadan, Ibadan, Oyo State, Nigeria

Upadhye et al. [12] reported a case of inguinal hernia in a unilaterally cryptorchid dog with omental herniation and attachment to the retained testicle. Here, we report a case of bowel incarceration in the vaginal tunic in a bilaterally cryptorchid dog. To the author's knowledge, this is the first case of bowel entrapment within the vaginal tunic associated with a patent inguinal ring of a cryptorchid dog. This presents the patent inguinal ring as a possible risk factor for bowel emergencies.

Case presentation

A three-and- half-year-old bilaterally cryptorchid Lhasa Apso weighing 6.8 kg was presented to the Veterinary Teaching Hospital, University of Ibadan, Nigeria with a painful subcutaneous swelling at the left inguinal area. The owner's complaints included vomiting for two days prior to presentation, anorexia, stranguria and inability to defecate.

At presentation, the patient was lethargic and inactive. Rectal temperature: 37.9 °C; heart and pulse rates: 92 beats per minute; normal capillary refill time (CRT < 2 s) and with a slightly higher than normal respiratory rate (112 breaths per minute). A large sausage-like swelling measuring 6.9×4.5 cm was observed at the left inguinal area, cranio-lateral to the prepuce (Fig. 1), which elicited pain response upon palpation. Haematology and biochemical analyses revealed mild band-neutrophilia, lymphopenia and hyperglobulinaemia, with slightly elevated blood urea nitrogen (BUN) and creatinine (azotaemia). All the other haematological and blood chemistry values were within normal reference ranges (Additional file 1). Urine collected via catherisation revealed haematuria, moderate proteinuria and mild bilirubinuria, and presence of phosphate crystals in the slightly acidic urine (pH 6) (Additional file 2). Ultrasound examination revealed a fluid-filled sac at the inguinal region enclosing the retained left testicle and a loop of bowel. Few small-sized calculi were also observed in the urinary bladder (Fig. 2). An abdominal radiograph revealed an area of fluid

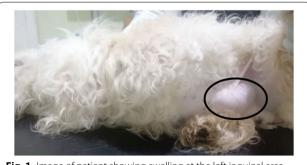

Fig. 1 Image of patient showing swelling at the left inguinal area (indicated by circle)

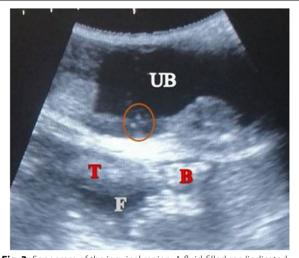

Fig. 2 Sonogram of the inguinal region. A fluid-filled sac (indicated by anechoic area marked F) containing the left testicle (hypoechoic area marked T) and a segment of bowel within the vaginal tunic (hyperechoic area marked B). Few small-sized calculi were also observed (indicated by circle) in the urinary bladder (UB)

opacity at the left inguinal region and gas-filled loops of intestine cranial to the swelling (Fig. 3), indicative of an obstruction. The patient was prepared for emergency surgery.

Patient peri-operative stabilisation process was achieved with lactated Ringer's solution (Ashmina Ltd, Nigeria) and antibiotic therapy (amoxicillin, Pamoxil, Yanzhou Xier Kangtai Pharmaceutical Co. Ltd., China) at 10 mg/kg administered intravenously via the cephalic vein through a pre-placed gauge 21 scalp vein set. The patient was premedicated with 2% acepromazine (Novartis Animal Health UK Ltd, UK) and 1% butorphanol (Torbugesic, Fort Dodge, USA) administered

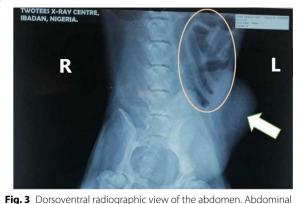

Fig. 3 Dorsoventral radiographic view of the abdomen. Abdominal radiograph revealed area of fluid opacity (arrow) and gas-filled loops of intestine (circle) cranial to the area of swelling

via intramuscular injection, both at doses of 0.1 mg/kg. Epidural nerve block was achieved with 2% lidocaine (Andralocain+AD, Amakin Pharmaceutical Limited, India) and 0.5% bupivacaine (Duracaine, Myungmoon Pharm. Co. Ltd, China) (Ratio 1:1) as previously described [13]. The patient was aseptically prepared, placed in dorsal recumbency and draped for surgery. A 5 cm skin incision was made over the swelling at the left inguinal area, cranio-lateral to the prepuce. After incision of the swelling with a scalpel blade size 15 and opening of the swelling with a Metzenbaum scissor, 25 mL of fluid was aspirated. Upon exposure, the left testicle covered with tunica albuginea was observed at the distal end of the blind sac (vaginal tunic). Proximal to it and overlying the testicular vessels was a small loop of colon projecting into the proximal portion of the tunic about 2 cm from the outer inguinal ring and anchored in place by a small hard faecal pellet. The incarcerated colon portion which enclosed the faecal pellet was congested (Fig. 4). Adhered mesentery was detached, and the incarcerated bowel loop was removed from the vaginal tunic. The faecolith was moved caudally and the entrapped loop was examined for viability. An observed mesenteric tear was repaired with 2-0 polyglycolic acid (Covidien Ireland Limited, USA) in a simple continuous pattern. The bowel segment was copiously lavaged with warm normal saline solution and returned into the abdominal cavity. The retained left testicle as well as the vaginal tunic were ligated with size-0 chromic gut (Anhui Kangning Industrial Ltd, China), transected and submitted for histopathological examination. The inguinal ring was repaired with 2-0 polyglycolic acid (Covidien Ireland Limited, USA) using a simple interrupted suture pattern. The incision on the swelling was closed routinely in three layers with 2-0 polyglycolic acid (Covidien Ireland Limited, USA) for the muscles and subcutis, and size 2-0 nylon sutures (Huaivin Medical Instruments Co. Ltd, China) for the skin as earlier described [4]. Cryptorchidectomy was performed for the right testicle as well, which was palpated caudolateral to the prepuce (Figs. 5, 6).

Following surgery, oral amoxicillin (Amoxil, Medreich Ltd, India) was prescribed to be administered for 5 days at a dosage of 15 mg/kg twice daily. The patient recovered uneventfully, and sutures were removed after 2 weeks. The client was also advised to feed a specialised diet (Royal Canin[®] Urinary SO) to aid in dissolving the urinary calculi observed at ultrasonography.

The result of histopathological evaluation revealed accentuation of the tunica albuginea, marked testicular hypoplasia with the tubules showing Sertoli cell only pattern and complete lack of germ cells. Some of the tubules were also degenerated, distorted with thickened basement membrane, and hyalinised. There was moderate

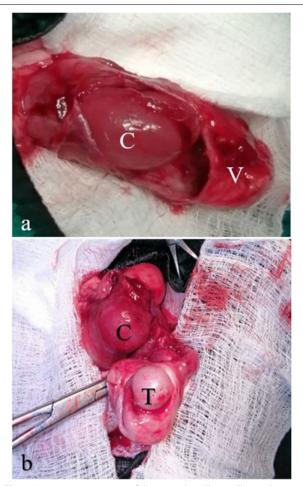

Fig. 4 Intraoperative images of the incised swelling. **a** Shows the incarcerated loop of colon (C) observed within the vaginal tunic (V). **b** Shows the exposed retained left testicle (T) and the loop of colon (C), both observed within the vaginal tunic

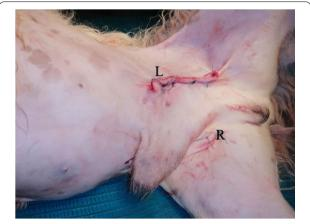

Fig. 5 Image of patient after bilateral cryptorchidectomy. The positions of the testes prior to removal are indicated by R for the right testicle and L for the left

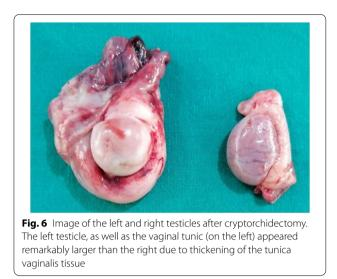

interstitial fibrosis, and accentuation of interstitial endocrine cells.

Discussion and conclusion

Bowel incarceration is a surgical emergency [14] with clinical signs characteristic of acute abdomen [15], a term used to describe sudden onset of abdominal pain and discomfort [4, 16]. Clinical signs are non-specific and include depression, anorexia, abdominal pain, vomiting and/or diarrhoea [15, 16]. Identification of the specific cause of the condition in dogs is often unattainable without thorough laboratory and proper diagnostic imaging techniques [17]. In this case, the patient was presented with depression, anorexia, abdominal pain and vomiting, all of which are classic signs of acute abdomen. This necessitated the use of ultrasonographic and radiologic techniques which revealed bowel obstruction, evident on the radiograph by the gas-filled loops of intestine cranial to the area of swelling and on the sonogram by hypoechoic bowel segment bathed in anechoic fluid within a hyperechoic sac. The mild band-neutrophilia, lymphopenia and hyperglobulinaemia observed were classical bone marrow signalling responses to mitigate infection in such obstructive enterocolitis and enterotoxaemia caused by the incarcerated bowel [18].

The exact aetiology of the condition in this case was idiopathic. The patent inguinal ring in cryptorchid dogs has been reported as a predisposing factor in the development of inguinal hernias [3, 4]. Aside congenital body wall defects, trauma and increased intraabdominal pressure have been documented [19]. The accidental diagnosis of urinary calculi with associated stranguria may be connected with aetiology of the condition in this patient. Lhasa Apsos are predisposed to struvite and calcium oxalate calculi [4], which may have resulted in the pre-renal azotaemia observed in this case. Calculi-induced stranguria with associated straining causes increased intraabdominal pressure and bowel hypermotility [20]. The bowel peristaltic force may have forced the segment of colon into an apparent patent inguinal ring with a likely defective vaginal process resulting in the entrapment of the colon segment within the vaginal tunic.

Cryptorchidism is a condition in dogs with multifactorial aetiologies including heredity. In spite of several studies to understand the genetic and molecular causes of the condition, the specific mechanisms leading to canine cryptorchidism are still unclear [9]. As a consequence, unilaterally cryptorchid dogs, though sometimes fertile, are discouraged from being bred to prevent passing on the implicated recessive gene trait to their offspring [21], and resultant development of Sertoli cell tumours or seminomas later in life [5, 6]. In this case, the left testicle appeared to be larger than the right (Fig. 6). The histological findings indicated testicular degeneration and hypoplasia characteristic of retained testicle without evidence of testicular tumour. The apparently larger size of the left testicle was therefore due to thickening and congestion of the tunica albuginea.

The development of inguinal hernias in cryptorchid dogs has been well documented [2-7, 9]. However, cases involving both testes and abdominal content enclosed in the hernia sac are rare. Upadhye et al. [12], in their report, observed omental herniation and attachment to a retained testicle in a unilaterally cryptorchid pug, but outside of the vaginal tunic. The peculiarity of this case is the herniation of a segment of the colon through the inguinal ring and subsequent incarceration within the vaginal tunic. The incarceration was also aided by the entrapment of the small pellet of faecolith, observed at surgery, which prevented the movement of the entrapped segment out of the vaginal tunic. This possibility of abdominal content dislocation through the patent inguinal ring of cryptorchid dogs and subsequent bowel incarceration poses a risk of bowel obstruction emergencies. It is therefore the authors' recommendation that cryptorchidectomy be considered to also preclude the possibility of bowel obstructive emergencies in cryptorchid dogs.

Supplementary Information

The online version contains supplementary material available at https://doi.org/10.1186/s13028-021-00586-y.

Additional file 1: The patient's full haematological and clinical chemistry report.

Additional file 2: Patient's urinalysis report.

Acknowledgements

The authors would like to acknowledge Mrs. OM Adekunle, Mr. RO Lasisi, Mrs. B Ogundiran and Mr. AJ Davidson, the staff of the Surgery Clinic, Veterinary Teaching Hospital, University of Ibadan, Nigeria for their immense contribution to the care of the patient, and the patient's owner, Mr. Y Otolorin for permission to publish the patient's details.

Authors' contributions

All the authors participated in managing the case, with ODE as the surgeon and COO as the anaesthetist. DOK, NSO and ODE contributed to writing and editing of the manuscript. All authors read and approved the final manuscript.

Funding

The pet was a hospital patient and the cost of management was partially funded by the owner at a subsidised rate provided by the management of the Veterinary Teaching Hospital, University of Ibadan, Nigeria.

Availability of data and materials

Data sharing is not applicable to this article as no datasets were generated or analysed during the present case.

Declarations

Ethics approval and consent to participate

The present case did not require official or institutional ethical approval. The patient was handled according to high ethical standards and national legislation.

Consent for publication

The owner's consent was obtained for the publication of this case.

Prior publication

The present case has not been previously published.

Competing interests

The authors declare that they have no competing interests.

Received: 11 February 2021 Accepted: 27 April 2021 Published online: 19 May 2021

References

- 1. Johnston SD, Kustritz MR, Olson PNS. Canine and feline theriogenology. 1st ed. Philadelphia: Saunders; 2001.
- Memon M, Tibary A. Canine and feline cryptorchidism. Ivis (En línea). 2001.
- Romagnoli SE. Canine cryptorchidism. Vet Clin North Am Small Anim Pract. 1991;21:533–44.

- 4. Fossum TW. Small animal surgery. 5th ed. Philadelphia: Elsevier Inc; 2018.
- Amann RP, Veeramachaneni DN. Cryptorchidism in common eutherian mammals. Reproduction. 2007;133:541–61.
- 6. Amann RP, Veeramachaneni DN. Cryptorchidism and associated problems in animals. Anim Reprod. 2018;3:108–20.
- Gradil C, McCarthy R. Cryptorchidism. In: Monnet E, editor. Small animal soft tissue surgery. Ames: Wiley-Blackwell; 2013. p. 681–5.
- Ger R, Monroe K, Duvivier R, Mishrick A. Management of indirect inguinal hernias by laparoscopic closure of the neck of the sac. Am J Surg. 1990:159:370–3.
- 9. Khan FA, Gartley CJ, Khanam A. Canine cryptorchidism: an update. Reprod Domest Anim. 2018;53:1263–70.
- Kawakami E, Tsutsui T, Saito S, Kakimoto T, Ogasa A. Changes in peripheral plasma luteinizing hormone and testosterone concentrations and semen quality in normal and cryptorchid dogs during sexual maturation. Lab Anim Sci. 1995;45:258–63.
- Pathirana I, Yamasaki H, Kawate N, Tsuji M, Büllesbach E, Takahashi M, et al. Plasma insulin-like peptide 3 and testosterone concentrations in male dogs: changes with age and effects of cryptorchidism. Theriogenology. 2012;77:550–7.
- Upadhye SV, Dakshinkar NP, Bhojne GR, Gawande AP, Khante GS, Ratnaparkhi AR, et al. Inguinal hernia associated with cryptorchidism in a Pug. J Bombay Vet College. 2014;2014:82.
- Tranquilli WJ, Thurmon JC, Grimm KA. Lumb and Jones' veterinary anesthesia and analgesia. 4th ed. Ames: Wiley; 2013.
- 14. House A, Brockman D. Emergency management of the acute abdomen in dogs and cats: 2. Surgical treatment. In Pract. 2004;26:530–7.
- 15. Pachtinger G. Acute abdomen in dogs & cats step-by-step approach to patient care. Today's Vet Pract. 2013;3:14–9.
- Boag A, Hughes D. Emergency management of the acute abdomen in dogs and cats. 1. Investigation and initial stabilisation. In Pract. 2004;26:476–84.
- Beal MW. Approach to the acute abdomen. Vet Clin North Am Small Anim Pract. 2005;35:375–96.
- Henry MCW, Moss RL. Necrotizing Enterocolitis. In: Holcomb GWI, Murphy PJ, Ostlie DJ, editors. Ashcraft's pediatric surgery. 5th ed. Philadelphia: W B. Saunders; 2010. p. 439–55.
- Pratschke K. Management of hernias and ruptures in small animals. Pract. 2002;24:570–81.
- 20. Smeak DD. Abdominal Hernias. In: Slatter DH, editor. Textbook of small animal surgery. 3rd ed. Philadelphia: Saunders; 2003. p. 452–5.
- 21. Mattos MRF, Simões-Mattos L, Domingues SFS. Cryptorchidism in dog. In Ciência Animal 2000;10.

Publisher's Note

Springer Nature remains neutral with regard to jurisdictional claims in published maps and institutional affiliations.

Ready to submit your research? Choose BMC and benefit from:

- fast, convenient online submission
- thorough peer review by experienced researchers in your field
- rapid publication on acceptance
- support for research data, including large and complex data types
- gold Open Access which fosters wider collaboration and increased citations
- maximum visibility for your research: over 100M website views per year

At BMC, research is always in progress.

Learn more biomedcentral.com/submissions

